

Generic Contrast Agents

Our portfolio is growing to serve you better. Now you have a *choice*.



[VIEW CATALOG](#)

AJNR

MR Imaging Findings of Spinal Posterior Column Involvement in a Case of Miller Fisher Syndrome

Nobuhiro Inoue, Homare Ichimura, Satoshi Goto, Yoichiro Hashimoto and Yukitaka Ushio

This information is current as of May 27, 2025.

AJNR Am J Neuroradiol 2004, 25 (4) 645-648
<http://www.ajnr.org/content/25/4/645>

MR Imaging Findings of Spinal Posterior Column Involvement in a Case of Miller Fisher Syndrome

Nobuhiro Inoue, Homare Ichimura, Satoshi Goto, Yoichiro Hashimoto, and Yukitaka Ushio

Summary: The site of lesions causing ataxia in Miller Fisher syndrome (MFS) remains in dispute. A 43-year-old man manifested rapidly progressive left-sided ptosis, bilateral abducens palsy, areflexia, and severe ataxia. Initial MR imaging showed confined lesions of the cauda equina with gadolinium enhancement. A diagnosis of MFS was made, and the patient underwent immunotherapy. His ophthalmoplegia disappeared, but other symptoms remained. Five months after onset, MR imaging disclosed lesions confined to the spinal posterior column, which were considered to result from involvement of posterior nerve roots of the cauda equina and to be responsible for his remaining severe ataxia.

Miller Fisher syndrome (MFS) is characterized by the clinical triad of ophthalmoplegia, ataxia, and areflexia (1), whereas its site of lesions, particularly of ataxia, is a matter of controversy (2–5). As a variant form of Guillain-Barré syndrome (GBS), MFS is generally thought to result from peripheral neuropathy (3, 6–8). Several MR imaging studies also have shown CNS abnormalities in MFS (9–13), which suggests that central lesions also are responsible for some clinical aspects of MFS. Here we report a patient with persistent severe ataxia in features of MFS whose MR imaging at the chronic stage showed lesions confined to the posterior column of the spinal cord.

Case Reports

One month after suffering an upper respiratory tract infection with flulike symptoms, a 43-year-old man experienced dysesthesia and hypesthesia in all extremities followed by the development of diplopia and ataxic gait. On admission, he was alert and oriented. Speech was not dysarthric. Left-sided ptosis and bilateral abducens palsy were noted. Because of severe truncal and limb ataxia, he could not maintain an upright position without support and was unable to walk, even with assistance. Deep tendon reflexes were negative. In all extremities, there was a marked deterioration of position and vibratory sensation with modest dysesthesia and hypesthesia. Mild weakness of muscle strength was also noted. On CSF examination, the protein content was 134 mg/dL; the cell count was

six cells/ μ L. Laboratory data, including CPK, were all within normal limits. Antibodies to gangliosides (GQ1b, GM1, GM1b, GM2, GD1a, GaNac-GD1a, GD1b, GD2, GT1a, and GT1b) and oligoclonal band were not detectable. The serum treponema pallidum hemagglutination test was negative. MR imaging performed on admission disclosed no apparent abnormalities in the brain, including the brain stem and cerebellum (Fig 1). At spinal MR imaging, however, gadolinium enhancement of the cauda equina was evident (Fig 2). A diagnosis of MFS was made, and the patient received 40 mg/kg/day of Gamma-globulin by intravenous administration for 5 days. Thereafter, his ophthalmoplegia disappeared, although severe ataxia, positional deficit, and lack of vibratory sensation persisted. He was seriously disabled, mainly because of truncal and limb ataxia. Somatosensory evoked-potential examination revealed no response to electric stimulation. Five months after onset, a repeat MR imaging study of his brain and spinal cord was performed and demonstrated on T2-weighted images hyperintense lesions confined to the spinal posterior column extending from the level of C1–T12 (Fig 3). No abnormalities were present on T1-weighted images or on the gadolinium-enhanced study.

Discussion

Almost 50 years ago, Miller Fisher described a rare clinical syndrome with rapid evolving severe ataxia, ophthalmoplegia, and areflexia (MFS). Currently, MFS is generally considered a variant of GBS, but pathophysiology continues to be debated. The prognosis of MFS is usually benign (14,) but disabling or even fatal outcomes are occasionally found (15). Our patient presented the clinical triad of MFS with prior infection. CSF analysis showed a highly elevated protein content and a low cell count. Laboratory data including serologic tests and the initial MR imaging findings were not suggestive for other diseases such as neurosyphilis or multiple sclerosis, and we made a diagnosis of MFS. Indeed, immunotherapy abolished his cranial nerve symptoms; however, severe ataxia due to positional deficit and lack of vibratory sensation persisted, rendering him severely disabled and unable to lead an independent life.

In a recent study of 50 consecutive patients with MFS (14), the incidence of impaired vibratory or deep sensation was less than 20%, and all patients were minimally or not at all disabled 6 months after onset. With respect to the characteristic clinical features and prognosis of MFS, our patient was unusual because he continued to manifest a severe, unresolved deficit of deep sensations.

Ataxia is the most controversial symptom in MFS. Fisher interpreted it as the manifestation of an unusual peripheral neuron lesion, although he also raised the possibility that it might be of cerebellar

Received May 20, 2003; accepted after revision June 24.

From the Department of Neurosurgery, Health and Insurance Hitoyoshi General Hospital (N.I., H.I.), Department of Neurosurgery, Kumamoto University Hospital (S.G., Y.U.), and Department of Neurology, Kumamoto Citizen's Hospital (Y.H.), Kumamoto, Japan.

Address correspondence to N. Inoue, MD, PhD, Department of Neurosurgery, Kumamoto Neurosurgical Hospital, 6-1-21 Honjo, Kumamoto, 860-0811 Japan.

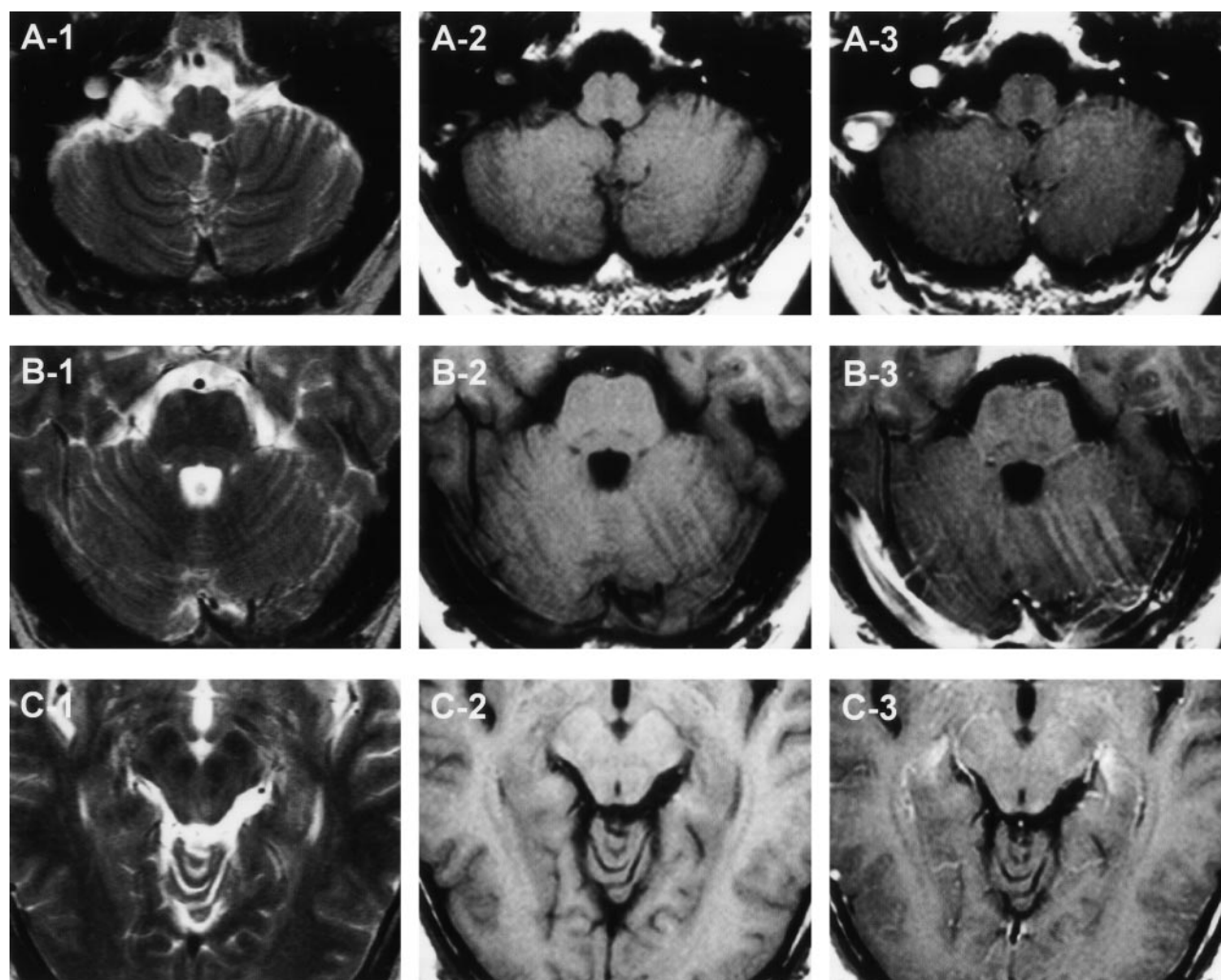

FIG 1. MR imaging findings of the posterior fossa on admission. A, Axial view at the level of medulla and cerebellum. B, Axial view at the level of pons and cerebellum. C, Axial view at the level of midbrain. T2-weighted image, T1-weighted image, and gadolinium-enhanced images of each section indicated as 1, 2, and 3, respectively.

origin (1). Other authors have supported his concept (3, 16, 17), and Kuwabara et al (18) recently suggested that MFS patients have dysfunction of the proprioceptive afferent system and their sensory ataxia may be caused by the selective involvement of muscle spindle afferents. On the contrary, several authors proposed that ataxia in MFS is caused by the lesion of the cerebellar efferent or afferent pathway in the brain stem (4, 10, 11, 13, 19–21). On repeat MR imaging studies in our patient, although lesions of the cauda equina were initially found on the admission, lesions confined to the spinal posterior column were noted at 5 months after onset. On the basis of these MR imaging findings with anatomic considerations, we suggest that in our patient the anterograde degeneration of the posterior tracts in the spinal cord may occur secondarily to the initial involvement of posterior nerve roots of the cauda equina, resulting in his unresolved severe ataxia. In an autopsy analysis of ataxic forms of GBS, Richter reported degeneration of sensory roots, root entry zones, and posterior tracts (22). In some patients with GBS, MR imaging revealed involvement of posterior

nerve roots, but not the posterior column, of the spinal cord (23, 24). With respect to lesion localization, debate continues on whether pure radicular involvement explains all the symptoms in MFS or whether ataxia is attributable to central and long-tract involvement. The imaging findings in our patient, who manifested involvement of the spinal posterior column, represent an important addition to the current understanding of pathophysiology of MFS.

Acknowledgments

We thank Dr. Nobuhiro Yuki of the Department of Neurology, Dokkyo University School of Medicine, Tochigi, Japan, for reviewing an earlier draft of the manuscript and providing critical suggestions.

References

1. Fisher M. An unusual variant of acute idiopathic polyneuritis (syndrome of ophthalmoplegia, ataxia and areflexia). *N Engl J Med* 1956;255:57–65
2. Ropper AH. The CNS in Guillain-Barré syndrome. *Arch Neurol* 1983;40:397–398

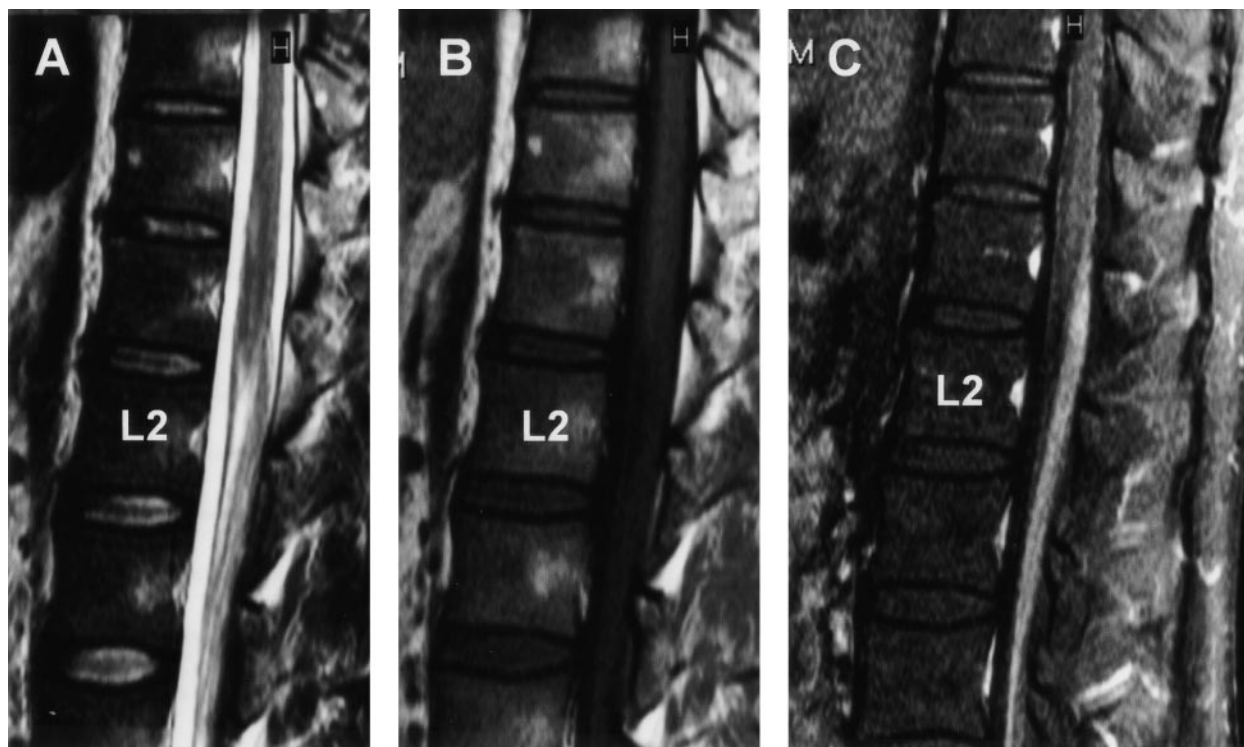

FIG 2. MR imaging findings of the sagittal spinal cord on admission at the lumbosacral level. A, T2-weighted image. B, T1-weighted image. C, Gadolinium-enhanced image. There is strong enhancement of the cauda equinae.

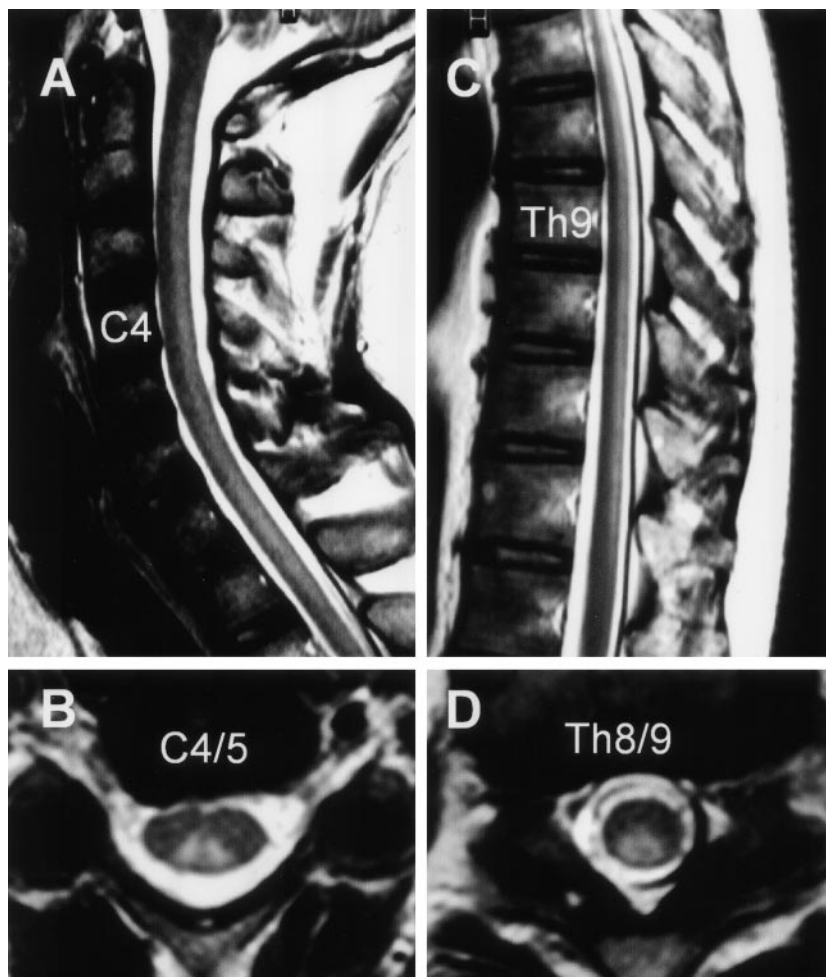

FIG 3. MR imaging findings on the spinal cord at 5 months after onset. Sagittal (A and C) and axial (B and D) views of T2-weighted images showing the hyperintense lesions confined to the spinal posterior column extending from the level of C1–Th12. A, Sagittal image of the cervical spine. B, Axial image at the level of C4/ C5. C, Sagittal image in the thoracic spine. D, Axial image at the level of T8/T9.

3. Ropper AH, Shahani B. **Proposed mechanism of ataxia in Fisher's syndrome.** *Arch Neurol* 1983;40:537-538
4. Meienberg OR. **Lesion site in Fisher's syndrome.** *Arch Neurol* 1984;41:250-251
5. Al-Din ASN. **The nosological position of the ophthalmoplegia, ataxia and areflexia syndrome: "the spectrum hypothesis."** *Acta Neurol Scand* 1987;75:287-294
6. Fross RD, Daube JR. **Neuropathy in the Miller Fisher syndrome: clinical and electrophysiological findings.** *Neurology* 1987;37:1493-1498
7. Jamal GA, Ballantyne JP. **The localization of the lesion in patients with acute ophthalmoplegia, ataxia, and areflexia (Miller Fisher syndrome): a serial multimodal neurophysiological study.** *Brain* 1988;111:95-114
8. Sauron B, Bouche P, Cathala EP, et al. **Miller Fisher syndrome: clinical evidence of peripheral origin in 10 cases.** *Neurology* 1984;34:953-956
9. Giroud M, Mousson C, Chalopin JM, et al. **Miller Fisher syndrome and pontine abnormalities on MRI: a case report.** *J Neurol* 1990;237:489-490
10. Petty RKH, Duncan R, Jamal GA, et al. **Brainstem encephalitis and the Miller Fisher syndrome.** *J Neurol Neurosurg Psychiatry* 1993;56:201-203
11. Urushitani M, Udaka Fukushima, Kameyama M. **Miller Fisher-Guillain-Barré overlap syndrome with enhancing lesions in the spinocerebellar tracts.** *J Neurol Neurosurg Psychiatry* 1995;58:241-243
12. Echaniz-Laguna A, Battaglia F, Heymann R, et al. **The Miller Fisher syndrome: neurophysiologic and MRI evidence of both peripheral and central origin in one case.** *J Neurol* 2000;247:980-982
13. Tezer FI, Gurer G, Karatas H, et al. **Involvement of the central nervous system in Miller Fisher syndrome: a case report.** *Clin Neurol Neurosurg* 2002;104:377-379
14. Mori M, Kuwabara S, Fukutake T, et al. **Clinical features and prognosis of Miller Fisher syndrome.** *Neurology* 2001;56:1104-1106
15. Blau I, Casson I, Lieberman A, Weiss E. **The not-so-benign Miller Fisher syndrome.** *Arch Neurol* 1980;37:384-385
16. Landaú WM, Glenn C, Dust G. **MRI in Miller Fisher variant of Guillain-Barré syndrome.** *Neurology* 1987;37:1431
17. Ropper AH. **Three patients with Fisher's syndrome.** *Neurology* 1988;38:1630-1631
18. Kuwabara S, Asahina M, Nakajima M, et al. **Special sensory ataxia in Miller Fisher syndrome detected by postural body sway analysis.** *Ann Neurol* 1999;45:533-536
19. Al-Din AN, Anderson M, Edwin R, Bickerstaff IH. **Brainstem encephalitis and the syndrome of Miller Fisher.** *Brain* 1982;105:481-495
20. Barontini F, Sita D. **The nosological position of Fisher's syndrome (ophthalmoplegia, ataxia, and areflexia).** *J Neurol* 1983;229:33-44
21. Taphoorn MJB, Lanting P, Hazenberg GJ, et al. **Observations on the lesion site in the Miller Fisher syndrome: presentation of a case including CT and MRI.** *Acta Neurol Scand* 1989;90:167-169
22. Richter RB. **The ataxic form of polyradiculoneuritis (Landry-Guillain-Barré syndrome).** *J Neuropathol Exp Neurol* 1962;21:171-184
23. Crino PB, Zimmerman R, Laskowitz D, et al. **Magnetic resonance imaging of the cauda equina in Guillain-Barré syndrome.** *Neurology* 1994;44:1334-1336
24. Byun WM, Park WK, Park BH, et al. **Guillain-Barré syndrome: MR imaging findings of the spine in eight patients.** *Radiology* 1988;208:137-141

Errata

The volume and page numbers for reference 16 were omitted in the article **Anatomic Dissection Tractography: A New Method for Precise MR Localization of White Matter Tracts**, AJNR 25:670–676, May 2004. The correct reference is:

Kier EL, Staib LH, Davis LM, Bronen RA. **MRI of the temporal stem: anatomic dissection tractography of the uncinate fasciculus, inferior occipitofrontal fasciculus, and Meyer's loop of the optic radiation**. *AJNR Am J Neuroradiol* 2004;25:677–691.

The page numbers for reference 2 were omitted in the article **MRI of the temporal stem: anatomic dissection tractography of the uncinate fasciculus, inferior occipitofrontal fasciculus, and Meyer's loop of the optic radiation**, AJNR 25:677–691, May 2004. The correct reference is:

Kier EL, Staib LH, Davis LM, Bronen RA. **Anatomic Dissection Tractography: A New Method for Precise MR Localization of White Matter Tracts**. *AJNR Am J Neuroradiol* 2004;25:670–676.

The authors and their affiliations are incorrectly listed in the article **Infantile Refsum Disease: Case Report**, AJNR 24:2082–2084, November/December 2003. The authors and their respective affiliations should be listed as:

Vaishali Choksi, Ellen Hoeffner, Ercan Karaarslan, Cengiz Yalcinkaya and Sinan Cakirer

From University of Michigan Health System, Department of Neuroradiology (V.C., E.H.), VKV Istanbul American Hospital, Department of Radiology (E.K.), Istanbul University, Cerrahpasa Medical Facility, Department of Neurology (C.Y.), and Istanbul Sisli Etfal Hospital, Department of Radiology (S.C.)

In the case report section of the article **MR Imaging Findings of Spinal Posterior Column Involvement in a Case of Miller Fisher Syndrome** which appears in the April 2004 issue of the AJNR (AJNR:25:645–648), the authors would like to acknowledge an error in the amount of Gamma-globulin administered as 400mg/kg/day as opposed to 40mg/kg/day as originally stated.