



Discover Generics

Cost-Effective CT & MRI Contrast Agents



WATCH VIDEO

AJNR

Retroclival Ecchordosis Physaliphora: MR Imaging and Review of the Literature

Florian Mehnert, Rudi Beschorner, Wilhelm Küker, Ulrich Hahn and Thomas Nägele

AJNR Am J Neuroradiol 2004, 25 (10) 1851-1855
<http://www.ajnr.org/content/25/10/1851>

This information is current as
of June 17, 2025.

Retroclival Ecchordosis Physaliphora: MR Imaging and Review of the Literature

Florian Mehnert, Rudi Beschorner, Wilhelm Küker, Ulrich Hahn, and Thomas Nägele

BACKGROUND AND PURPOSE: Ecchordosis physaliphora (EP), found in about 2% of autopsies, is a clinically inconspicuous notochordal remnant appearing at the dorsal wall of the clivus. To our knowledge, a systematic review of its MR features does not exist. The aim of this study was to describe the MR imaging findings of incidentally found retroclival EP with special respect to its differentiation from intradural chordomas.

METHODS: We reviewed 300 consecutive 1.5-T MR imaging studies that included thin-section transverse T2-weighted images of the skull base for the presence of a retroclival EP. In cases in which an EP was identified, two neuroradiologists observed MR signal intensity characteristics, contrast enhancement, size, form, stalk of EP, and signal intensity changes of the adjacent clivus.

RESULTS: Five cases with retroclival EP were found (incidence, 1.7%). In all cases, the ecchordoses was hyperintense on T2-weighted images and hypointense on T1-weighted images. Contrary to the reported findings in chordomas, none of the lesions showed contrast enhancement. In four cases, there were signal intensity changes in the adjacent clivus. A stalklike connection between clivus and EP was seen in three patients.

CONCLUSION: Because of the benign character of EP and the difficulties in its histopathologic differentiation from chordomas, precise knowledge of the radiologic characteristics of EP is important. On the basis of these five cases and a review of literature, contrast enhancement and the presence of clinical symptoms seem to be highly reliable parameters in the differential diagnosis of intradural chordoma and EP.

Ecchordosis physaliphora (EP) is a small, gelatinous tissue that is considered an ectopic notochordal remnant (1–4). This tissue is located in midline of the craniospinal axis, reaching from the dorsum sellae to the sacrococcygeal region. Intracranial EP is typically found intradurally in the prepontine cistern, where it is attached to the dorsal wall of the clivus via a small pedicle (1, 2, 5). Ecchordoses in this region are usually asymptomatic and found in about 2% of autopsies (1, 6, 7). Only a few reports in the literature provide the detailed radiologic features of a retroclival EP (4–6, 8), with none in neuroradiology journals, to our knowledge. The purpose of this study was to describe the MR imaging findings of five cases of asymptomatic retroclival EP.

On the basis of the cases reported in the literature

and the current knowledge about remnants of the notochord, there is no significant foundation for defining criteria to distinguish simple notochordal remnants from their aggressive counterparts (i.e., chordomas). Such criteria would be helpful in identifying cases that require further procedures, such as follow-up or surgery.

Methods

From January to September 2003, we reviewed 300 consecutive MR imaging studies that included thin-section (2 or 3 mm, gap of 10%) transverse T2-weighted images of the skull base. Patients with a known clival tumor (e.g., chordoma) were excluded. All MR imaging studies were screened for the incidental appearance of a small, retroclival, intradural mass consistent with an EP. If found, the cases were included for further evaluation. In all included patients, we searched for any previous MR imaging examinations or recent follow-up, if available.

All MR imaging examinations had been performed on a 1.5-T unit (Sonata; Siemens, Erlangen, Germany). We evaluated T2-weighted turbo spin-echo images (3 mm, gap of 10%, TR/TE of 4000–4320/90–109) and T1-weighted images obtained before (spin echo, 3–5 mm, gap of 10–20%, TR/TE of 600/12) and after (spin-echo flow compensated, 3–5 mm, gap of 10–20%, TR/TE of 615–647/17) the intravenous administration of gadopentetate dimeglumine, if available. Two independent senior neuroradiologists (W.K., T.N.) observed the T1

Received December 15, 2003; accepted after revision February 29, 2004.

From the Department of Neuroradiology (F.M., W.K., U.H., T.N.) and the Institute of Brain Research (R.B.), University of Tuebingen, Germany.

Address reprint requests to Florian Mehnert, MD, Department of Neuroradiology, University Tuebingen, Hoppe-Seyler-Str 3, D-72076 Tuebingen, Germany.

© American Society of Neuroradiology

TABLE 1: MR Characteristics of five patients with incidental finding of an echordosis physaliphora

Patient/Sex/ Age (y)	Size (mm)	Form	Signal Intensity Compared with Brain		Contrast Enhancement	T2 Signal-Intensity Changes at Clivus	Stalk Visible
			T1	T2			
1/M/71	6 × 5 × 13	Oval to lobulated	Low	High	No	Yes	Yes
2/M/38	5 × 4 × 5	Round	Low	High	No	No	No
3/M/74	6 × 5 × 5	Round	Low	High	No	Yes	Yes
4/F/55	4 × 3 × 5	Oval	Low	High	No	Yes	No
5/M/10	3 × 2 × 2	Oval	Low	High	No	Yes	Yes

FIG 1. Patient with known cavernoma in the medulla oblongata.

A, Sagittal T2-weighted image shows an incidental echordosis physaliphora at the dorsal wall of the clivus.

B, Intradurally, this is best delineated with a sagittal CISS sequence (3D, 1 mm, TR/TE of 12.06/6.03, flip angle of 70°).

C, Transverse 3-mm T2-weighted image shows hyperintense changes in the dorsal clivus that have a broad connection to the intradural part.

D, No enhancement is seen on this 3-mm contrast-enhanced T1-weighted image.



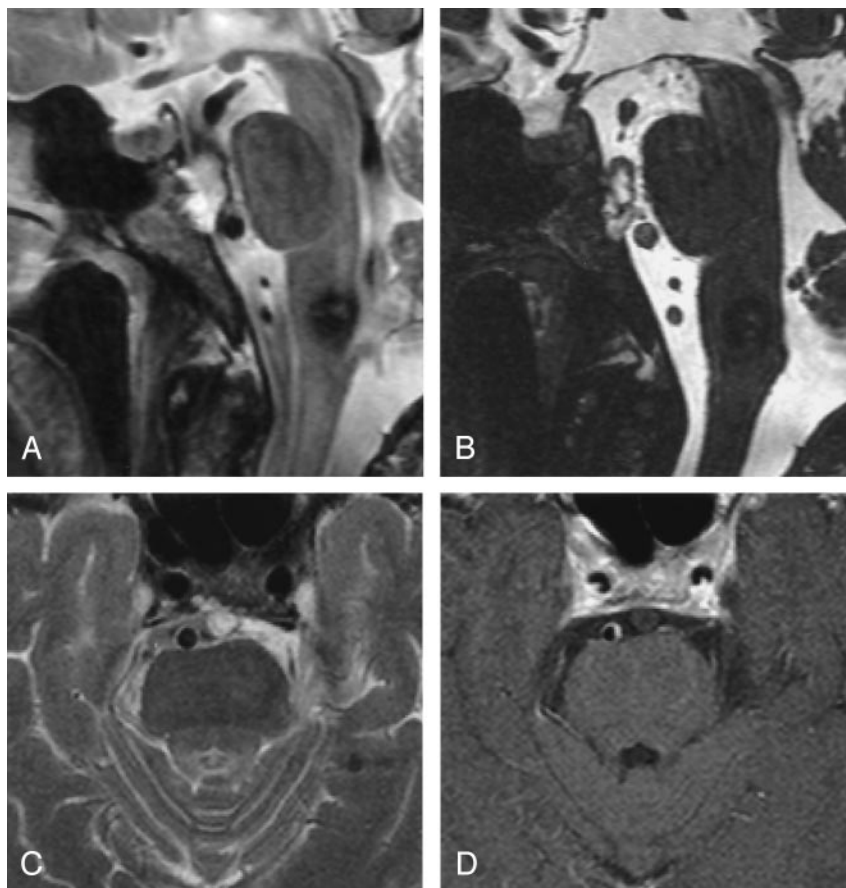

and T2 signal intensity of the EP, its contrast enhancement, its size and form, the presence of a stalk, and the signal intensity changes in the adjacent clivus by consensus reading.

Results

We identified five cases with an incidental finding of an EP. Therefore, the incidence in our study population was 1.7% (five of 300). All five patients had T1-weighted images, T2-weighted images, and contrast-enhanced T1-weighted images available for evaluation. In one patient (case 1), images from an earlier MR imaging examination were available. Patient data and MR characteristics of the echordoses are shown in Table 1.

Patient 1 underwent a control examination for a known cavernoma in the medulla oblongata. At the present examination the patient was asymptomatic. In

this patient, a thin-section, sagittal constructive interference in steady state (CISS) sequence had been included in the study (Fig 1). An older MR imaging examination from 2 years earlier was available; the images showed a constant size of the EP as far as it was assessable on thick MR sections.

Patient 2 had several spinal cord lesions suggestive of multiple sclerosis. The patient had no symptoms affecting the cranial nerves or brain stem. There were no MR signal intensity changes in the cerebral parenchyma except of a demyelinating lesion at the junction of medulla oblongata and cervical myelon. MR images showing the EP are illustrated in Figure 2.

Patient 3 had a known bronchial carcinoma and was symptomatic with diplopia corresponding to double-sided palsy of the third and fourth cranial nerve. MR imaging revealed a tumor infiltration of the cav-

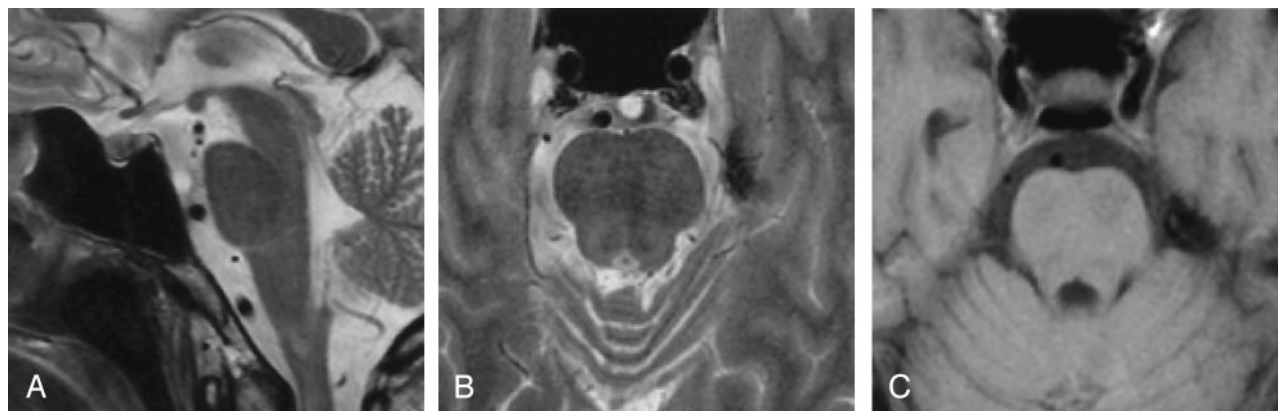

FIG 2. Patient with multiple myelitic lesions.

A and B, Sagittal and transverse T2-weighted 3-mm images incidentally show a round, retroclival ecchordosis physaliphora being spared in the dark signal intensity of CSF-related pulsation artifacts.

C, T1-weighted 5-mm image does not show this finding because of the similar signal intensity compared with that of CSF.

ernous sinus on both sides. As a metastatic tumor infiltration of the clivus was not present, and lumbar puncture did not show signs of carcinomatous meningitis, we regarded the small retroclival mass as an incidental EP.

In case 4, the patient had acute complaints of dizziness with unilateral vestibular loss. MR imaging was performed to rule out a vestibular schwannoma. The findings were unremarkable except unspecific hyperintense T2 signal intensity changes in the pons and a small retroclival EP.

Patient 5 was a 10-year-old boy with recurrent mesencephalic infarction. MR imaging had been performed because of another episode of acute intermittent diplopia. Diffusion imaging showed a small acute ischemia in the mesencephalon. Otherwise, the images of the cerebrum were normal. A small EP was found in the retroclival CSF space.

In all five patients, the ecchordoses were hyperintense on T2-weighted images and hypointense on T1-weighted images. All signal intensity changes were homogenous. No EP showed contrast enhancement. In four of five cases, signal intensity changes in the adjacent clivus had characteristics similar to those of the intradural part. In three cases, a connection or stalk was seen between the clivus and the intradural EP.

Discussion

Phylogenetically, the notochord is the primitive skeleton of vertebrates. As the axial skeleton develops, the notochord becomes incorporated into the vertebral column along most of its length and ultimately contributes to the formation of the nucleus pulposus of the intervertebral disk. However, at the two poles of the skeleton—the dorsum sellae and the sacrococcygeal region—the fate of the notochord is more variable and correlates with the presence of aberrant notochordal tissue in later life (9). Intracranially, the notochord describes a sigmoid curve through the clivus. Thereby, it reaches the surface of the bone three times (posterior clivus, pharyngeal

surface, dorsum sellae), possibly resulting in ectopic location of notochordal tissue (9).

Luschka first described the finding of pathologic ectopic notochordal tissue at the posterior clivus in 1856 (1, 7). In 1857, Virchow gave the first microscopic description and called the lesion *ecchondrosis physaliphora*, believing it to be a process affecting the cartilage of the spheno-occipital synchondrosis. One year later, Müller proposed a notochordal origin. In 1894, Rippert found notochordal remnants in 2% of random autopsies and coined the term *ecchordosis* (1). Although the term *ecchordosis physaliphora* for the benign, hamartomatous lesion at the clivus is now widely accepted, there is some confusion about its distinction from intradural chordoma (1, 4, 7).

Chordomas, the malignant counterparts of ecchordoses, are rare neoplasms of notochordal origin constituting 2–4% of primary bone tumors, with a lower prevalence than EP (2, 10, 11). Moreover, in contrast to EP, which is usually intradural, chordomas mostly arise extradurally and lead to bone destruction. Rare cases of extraosseous *intradural chordoma* have been reported and are supposed to have a prognosis better than that of classical chordomas (1, 4, 12).

Small samples of ecchordoses and chordomas are—apart from an infiltrative growth in chordomas—indistinguishable on the basis of histology, immunohistochemistry, and ultrastructural study; this observation supports the concept of a common origin from the notochord (1, 2, 7, 11, 12). Although some histopathologic findings, such as hypocellularity, sparse pleomorphism, and absence of mitoses (6, 13), may be helpful for differentiating EP from chordoma, they are not diagnostic criteria. The MIB-1 labeling index as a marker of proliferation rate is considered helpful in distinguishing EP from chordomas and reportedly well correlated with recurrences in chordomas (6, 12, 14, 15). However, it is not clear whether an EP can be a precursor of a chordoma (4, 11, 12, 16).

Lately, confusion has arisen around the issue of whether intradural chordoma and large EP are different entities or whether they can be subsumed un-

TABLE 2: Reported cases with prepontine ecchordosis physaliphora and intradural chordoma including MRI

Author and Year	Reported Diagnosis	Symptoms	Size (cm)	Signal Intensity		Contrast Enhancement
				T1	T2	
Macdonald et al, 1990 (8)	Ecchordosis	CSF fistula	1.5*	Low	High	NA
Watanabe et al, 1994 (19)	Ecchordosis	None	NA	Low	High	No
Akimoto et al, 1996 (15)	Ecchordosis	Headache	NA	Low	High	No
Toda et al, 1998 (5)	Ecchordosis	Headache	1.5	Low	High	No
Rodriguez et al, 1999 (4)	Ecchordosis	Dizziness	3	Low	High	No
Cha et al, 2002 (6)	Ecchordosis	Headache, dizziness	1.5	Low	High	No
Mapstone et al, 1983 (16)	Intradural chordoma	Cranial nerve V–VII palsy	2.5*	Low	High	Yes
Yuhi et al, 1986 (20)	Intradural chordoma	Cranial nerve VII–X palsy	NA	Low	High	Yes
Tashiro et al, 1994 (17)	Intradural chordoma	Tetraparesis, cranial nerve V and VII–XII palsy	3.5	Low	High	Yes
Nishigaya et al, 1998 (12)	Intradural chordoma	Ataxia, dysarthria, nystagmus	4	Low	High	Yes

Note.—NA indicates not available.

*Estimated from pictures.

der one term (1, 4, 11, 17). Wolfe et al (1) proposes the term *intradural chordoma* for all lesions, whereas Rodriguez et al (4) believes that all instances of symptomatic, intradural, extraosseous physaliphorous cell growth should be classified as giant or symptomatic EP as long as the existence of an intradural chordoma is not definitely proved.

Although chordomas are generally associated with symptoms, an EP is usually asymptomatic. Nevertheless, some reports have described symptomatic retroclival ecchordoses (8, 18). Stam et al (18) described a case with fatal pontine hemorrhage caused by an EP. Macdonald et al (8) reported a patient with a CSF fistula secondary to an EP. All other histologically confirmed cases of EP had nonspecific symptoms, such as headache or dizziness, that are only questionably associated with the ecchordosis itself (4–6, 15) or incidental findings (19). In contrast, all reported cases of retroclival intradural chordoma had brain stem symptoms or cranial nerve palsy (1, 12, 16, 17, 20, 21).

In the literature, we found only six cases of retroclival EP documenting the radiologic findings (4–6, 8, 15, 19) (Table 2). CT seems to have limited utility because of the small size of the lesion and the possible artifacts in the posterior fossa. Magnified bone windows and CT cisternography have been useful in determining the appropriate diagnosis (5, 8). A tiny, osseous stalk of the ecchordosis has also been reported (5).

As shown in this study, MR imaging is of great use in detecting and precisely localizing EP at the typical site, when thin-section images are obtained. As in all reported giant or symptomatic cases, EP appears hypointense on T1-weighted images and hyperintense on T2-weighted images (4, 5, 6, 8, 15, 19). These signal intensity characteristics resembling those of CSF limit visibility on 5–6-mm-thick transverse images. CSF pulsation artifacts in the prepontine cistern seem to be useful in recognizing these lesions on thin T2-weighted images, as the hyperintense EP is spared within the dark signal intensity of pulsation artifacts. Reports of symptomatic cervical EP at the occipito-

cervical junction show similar MR signal intensity characteristics (13, 22).

A contrast enhancement study adds important diagnostic information. None of our cases and none of the cases reported in literature (4–6, 15, 19) have shown a substantial enhancing effect in retroclival EP. In contrast, chordomas generally enhance after application of contrast medium (10). Regarding the reported cases of intradural chordoma examined with MR imaging (12, 16, 17, 20), all of them show considerable contrast enhancement (Table 2). It was proposed that an enhancement effect of a retroclival, intradural lesion might indicate a chordoma or another malignant tumor (e.g., metastasis), whereas lack of enhancement might be a sign of an EP (5).

In our study, we did not have a histologic confirmation of the diagnosis EP. Apparently, patients with this asymptomatic and incidental lesion do not undergo surgery. However, in all of our cases, we feel confident about the diagnosis because of the typical appearance in comparison to the pathologic descriptions.

Conclusion

Thin-section T2-weighted images can precisely demonstrate retroclival EP. Typically, EP appears hypointense on T1-weighted images and hyperintense on T2-weighted images, and it shows no contrast enhancement. In most cases, the T2 signal intensity changes reach to the posterior wall of the clivus. The absence of clinical symptoms and lack of contrast enhancement on MR imaging might help in distinguishing EP from other retroclival masses. Follow-up examinations of more patients with EP will be helpful for establishing precise diagnostic criteria and guidelines.

References

1. Wolfe JT III, Scheithauer BW. "Intradural chordoma" or "giant ecchordosis physaliphora"? Report of two cases. *Clin Neuropath*

- 1987;6:98–103
2. Lantos PL, Louis DN, Rosenblum MK, Kleihues P. **Tumours of the nervous system.** In: Graham DI, Lantos PL, eds. *Greenfield's Neuropathology*. 7th ed. Vol. 2. London: Arnold; 2002;767–1052
3. Condgon CC. **Benign and malignant chordomas: a clinico-anatomical study of twenty-two cases.** *Am J Pathol* 1952;28:793–810
4. Rodriguez L, Colina J, Lopez J, Molina O, Cardozo J. **Intradural prepontine growth: giant ecchordosis physaliphora or extraosseous chordoma?** *Neuropathology* 1999;19:336–340
5. Toda H, Kondo A, Iwaski K. **Neuroradiological characteristics of ecchordosis physaliphora: case report and review of the literature.** *J Neurosurg* 1998;89:830–834
6. Cha ST, Jarrahy R, Yong WH, Eby T, Shahinian HK. **A rare symptomatic presentation of ecchordosis physaliphora and unique endoscope-assisted surgical management.** *Minim Invas Neurosurg* 2002;45:36–40
7. Ho KL. **Ecchordosis physaliphora and chordoma: a comparative ultrastructural study.** *Clin Neuropathol* 1985;4:77–86
8. Macdonald R, Cusimano M, Deck J, Gullane P, Dolan E. **Cerebrospinal fluid fistula secondary to ecchordosis physaliphora.** *Neurosurgery* 1990;26:515–519
9. Sassin JF. **Intracranial chordoma.** In: Vinken PJ, Bruyn GW, eds. *Handbook of Clinical Neurology*. Vol. 18. *Tumours of the Brain and Skull, Part III*. New York: Elsevier; 1975;151–164
10. Erdem E, Angtuaco EC, Van Hemert R, Park JS, Al-Mefty O. **Comprehensive review of intracranial chordoma.** *Radiographics* 2003;23:995–1009
11. Burger PC, Scheithauer BW, Vogel FS. *Surgical Pathology of Nervous System and Its Coverings*. New York: Churchill Livingstone; 2002;23–26
12. Nishigaya K, Kaneko M, Ohashi Y, Nukui H. **Intradural retroclival chordoma without bone involvement: no tumor regrowth 5 years after operation—case report.** *J Neurosurg* 1998;88:764–768
13. Ng SH, Ko SF, Wan YL, Tang LM, Ho YS. **Cervical ecchordosis physaliphora: CT and MR features.** *Br J Radiol* 1998;71:329–331
14. Matsuno A, Sasaki T, Nagashima T. **Immunohistochemical examination of proliferative potentials and the expression of cell cycle-related proteins of intracranial chordomas.** *Hum Pathol* 1997;28:714–719
15. Akimoto J, Takeda H, Hashimoto T, Haraoka J, Ito H. **A surgical case of ecchordosis physaliphora.** *No Shinkei Geka* 1996;11:1021–1025
16. Mapstone T, Kaufman B, Ratcheson R. **Intradural chordoma without bone involvement: nuclear magnetic resonance (NMR) appearance—case report.** *J Neurosurg* 1983;59:535–537
17. Tashiro T, Fukuda T, Inoue Y, et al. **Intradural chordoma: case report and review of literature.** *Neuroradiology* 1994;36:313–315
18. Stam FC, Kamphorst W. **Ecchordosis physaliphora as a cause of fatal pontine hemorrhage.** *Eur Neurol* 1982;21:90–93
19. Watanabe A, Yanagita M, Ishii R, Shirabe T. **Magnetic resonance imaging of ecchordosis physaliphora: case report.** *Neurol Med Chir (Tokyo)* 1994;34:448–450
20. Yuh H, Asakura T, Tomosugi T, Kusumoto K, Awa H, Uetsuhara K. **A case of clival chordoma without bone destruction.** *No Shinkei Geka* 1986;14:547–552
21. Hardie RC. **Magnetic resonance appearance of a rare intradural chordoma.** *Wis Med J* 1992;91:627–628
22. Kurokawa H, Miura S, Goto T. **Ecchordosis physaliphora arising from the cervical vertebra, the CT and MRI appearance.** *Neuroradiology* 1998;30:81–83