



Discover Generics

Cost-Effective CT & MRI Contrast Agents



FRESENIUS
KABI

WATCH VIDEO

AJNR

Development of the Temporal Lobe in Infants and Children: Analysis by MR-Based Volumetry

Hidetsuna Utsunomiya, Koichi Takano, Masatoshi Okazaki and Akihisa Mitsudome

AJNR Am J Neuroradiol 1999, 20 (4) 717-723

<http://www.ajnr.org/content/20/4/717>

This information is current as of June 20, 2025.

Development of the Temporal Lobe in Infants and Children: Analysis by MR-Based Volumetry

Hidetsuna Utsunomiya, Koichi Takano, Masatoshi Okazaki, and Akihisa Mitsudome

BACKGROUND AND PURPOSE: Recent advances in data-processing techniques have allowed more accurate MR-based volumetric measurement than was possible in the past. The purpose of this study was to use this technique to evaluate the development of the temporal lobes in childhood.

METHODS: The study group consisted of 42 subjects aged 3 weeks to 14 years (mean age, 5 years), all with normal findings on a routine MR study and none with a history of epilepsy. MR images were acquired on a 1.0-T system using a T1-weighted 3D ultrafast gradient-echo sequence. The volumes of the hippocampal formations and temporal lobes were measured by using a workstation, and the percentage of hippocampal formations in the temporal lobes was calculated. Myelination in the limbic system and related structures was also evaluated.

RESULTS: The volume of the hippocampal formations increased sharply until the age of 2 years, and continued to increase slowly thereafter. However, the percentage of hippocampal formations in the temporal lobes showed a negative correlation with age. The hippocampal formations on the right side were larger than those on the left in 38 cases (91%), and the anterior temporal lobes on the right were larger than those on the left in 32 cases (76%). This right-left asymmetry of the hippocampal formations and anterior temporal lobes was observed from early infancy, and these differences were statistically significant. A longitudinal fasciculus of high signal intensity was seen in the white matter beneath the subiculum by about 3 months of age.

CONCLUSION: MR-based volumetry established developmental characteristics of the temporal lobe, such as a hippocampal growth spurt, a growth difference between the hippocampal formation and the rest of the temporal lobe, and right-left asymmetry. Knowledge of these characteristics may aid in the understanding of hippocampal and temporal lobe abnormalities in children.

The temporal lobe and its components play a functional and/or etiologic role in language production, memory, and complex partial seizure disorders (1-3). The hippocampal formation, which is a component of the medial temporal lobe, has received particular attention owing to its role in seizure disorder and memory (4-8).

MR imaging has been used in biometric studies of the hippocampal formation and anterior temporal lobe for several years (9-19). To investigate the relationship between MR-based volumetric measurements of the temporal lobe and pathologic

states involving the temporal lobes, Jack et al (9) established normative volumetric values of the right and left hippocampal formations and anterior temporal lobes in young adults aged 20 to 40 years. However, to our knowledge, no attempt has been made to describe the appearance and growth of the temporal lobes in infants and children.

Recently, abnormal hippocampal formations have been described in congenital brain anomalies in children, such as agenesis of the corpus callosum, lissencephaly, and holoprosencephaly, and these abnormalities have been thought to show incomplete development of the limbic system, including the hippocampal formations (20-22). Because knowledge of the normal developmental changes of the temporal lobe may help us understand the pathologic origins of the maldevelopment of the limbic system or other temporal lobe abnormalities, we decided to study the normal volumetric development of the temporal lobe, including the hippocampal formation, in childhood. In addition,

Received July 1, 1998; accepted after revision December 18.

From the Departments of Radiology (H.U., M.O.) and Pediatrics (A.M.), Fukuoka University School of Medicine; and the Department of Radiology, Fukuoka University Chikushi Hospital (K.T.), Fukuoka, Japan.

Address reprint requests to Hidetsuna Utsunomiya, MD, Department of Radiology, Fukuoka University School of Medicine, 7-45-1, Nanakuma, Jonan-ku, Fukuoka 814-0180, Japan.

© American Society of Neuroradiology

FIG 1. Outlines of the hippocampal formation on coronal reconstructed images (perpendicular to the AC-PC line) in a 1-month-old girl.

A, Rostral part of the hippocampal head: the low intensity of the unmyelinated alveus demarcates the boundary between the hippocampal head and overlying amygdala.

B, Hippocampal head at the level of the posterior uncus: the dorsal boundary is outlined by the floor of the inferior horn.

C, Hippocampal body: The medial landmark is the arbitrary line in the middle of the subiculum.

D, Hippocampal tail: the medial boundary is cut through the middle between the most lateral part of the hippocampus and the most medial part of the isthmus.



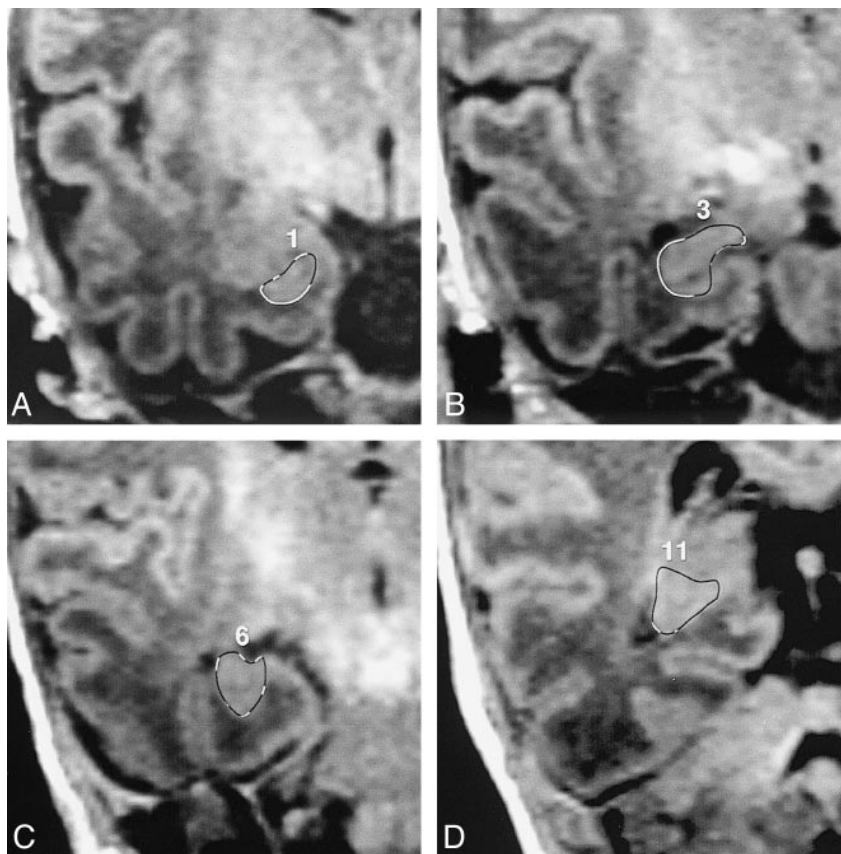

we assessed myelination of the white matter fasciculus in the limbic system and its related structures.

Methods

Subjects

The study group consisted of 42 Japanese children, including 19 boys and 23 girls, ranging in age from 3 weeks to 14 years (mean age, 5 years). Clinical indications for MR imaging were suspected perinatal hypoxia ($n = 12$), migraine ($n = 9$), short stature ($n = 6$), cyanotic or syncope attack ($n = 3$), suspected seizure disorders ($n = 3$), macrocephaly ($n = 3$), dizziness attack ($n = 2$), suspected speech delay ($n = 2$), trauma ($n = 1$), and unilateral meatal atresia ($n = 1$). All subjects had normal neurologic development, and in all cases the routine MR findings were normal. Information about handedness was not available.

MR Acquisition

MR examinations were performed using a 1.0-T system with a quadrature head coil. Volumetric studies were performed using a T1-weighted 3D ultrafast gradient-echo sequence with preparation inversion pulse and the following parameters: 13–17/6–8/2 (TR/TE/excitations), flip angle, 25°; inversion time, 600; field of view, 180 to 230 mm; matrix, 256 × 205; slab thickness, 60 to 75 mm, and 40 to 50 partitions with an in-plane resolution of 0.9 × 1.1 mm. All data acquisition was performed in the coronal plane, which was perpendicular to the anterior commissure–posterior commissure (AC-PC) line, since this line is used as a stereotactic coordinate of neuroanatomy (23).

Volumetric Measurement

Each acquisition was transferred to a Sparc station 5 (Sun Microsystems, Mountain View, CA) and analyzed using Easy Vision CT/MR software (Release 2; Philips Medical Systems, Eindhoven, the Netherlands). From each set of volumetric data, coronal multiplanar reconstruction (MPR) images, which were perpendicular to the AC-PC line, were created with section intervals of 2 mm and a magnification factor of ×4. On these MPR images, one experienced neuroradiologist determined the area of interest by combining a thresholding technique, segmentation with a region-growing algorithm (24, 25) and manual tracing with a 3D mouse-guided cursor, which appeared simultaneously at the same location in all the active visualized planes; this device permits the operator to know the exact anatomic location of the cursor (19). The volumes of the right and left hippocampal formations and anterior temporal lobes were then calculated by counting voxels.

Boundaries of the Hippocampal Formation and Temporal Lobe

The boundaries of the hippocampal formation were outlined manually (19) (Fig 1). The ventral boundary was delineated by the white matter of the parahippocampal gyrus. Dorsally and laterally, the alveus or floor of the inferior horn provided a landmark for the hippocampal head. It almost always allows the observer to differentiate the hippocampal head from the overlying amygdala using a 3D cursor. However, in some of the neonates or young infants, in whom myelination of the alveus was incomplete, it was difficult to distinguish between these structures, and the observer had to make some arbitrary judgments regarding the boundaries between the most rostral part of the hippocampal head and amygdala. The amygdalo-hippocampal area was cut by a horizontal line to the alveus. At the level of the hippocampal body, we included the alveus

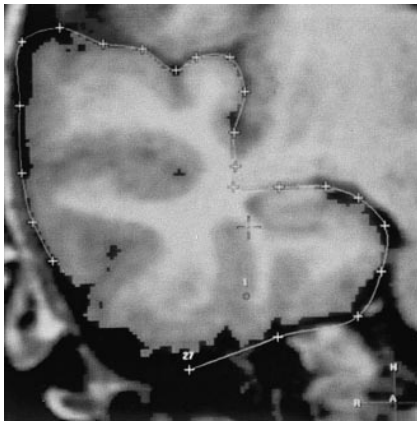

FIG 2. Outlines of the anterior temporal lobe using seed-point and region-growing algorithms on a coronal reconstructed image in an 8-year-old girl. The temporal stem was separated from the overlying hemisphere by tracing a line that extended horizontally from medial to lateral through the choroidal fissure, vertically through the temporal stem from the temporal horn to the inferior aspect of the vertical portion of the sylvian fissure, and horizontally between the frontal and temporal opercula.

overlying the cornu ammonis, fimbria, and dentate gyrus in the measurement. The dorsal and lateral boundary was also outlined by the alveus or floor of the inferior horn. Medially, we chose an arbitrary landmark located in the middle of the subiculum. To delineate a more caudal portion of the hippocampal formation, the origin of the crus fornicis was cut along the extent of the alveus. The medial landmark was defined by a middle portion between the most lateral part of the hippocampus and the most medial part of the isthmus. The section that showed the entire length of the crus fornicis was considered the posterior limit of the hippocampal tail.

The right and left posterior boundaries of the temporal lobes were cut by coronal planes, which were perpendicular to the AC-PC line, that passed through the posterior limits of the hippocampal tails. On the anterior aspects, we outlined this structure using a thresholding technique, since the circumference of the temporal lobe is completely delineated by the subarachnoid space. More posteriorly, according to the protocol described by Jack et al (9), the temporal stem was manually separated from the overlying hemisphere by tracing a line that extended horizontally from medial to lateral through the choroidal fissure, vertically through the temporal stem from the temporal horn to the inferior aspect of the vertical portion of the sylvian fissure, and horizontally between the frontal and temporal opercula (Fig 2).

On the basis of the numerical values of volume obtained by the 3D software, we calculated the relative percentages of the right and left hippocampal formations within the whole anterior temporal lobes for each subject.

Myelination in the Limbic System and Related Structures

On the basis of the intensity of white matter relative to that of gray matter (intensity of the neocortex in the temporal lobe), we categorized myelination into three grades and scored each grade as follows: 1 = lower intensity than gray matter or isointensity (intensity equal to that of gray matter), 2 = higher intensity than gray matter, 3 = much higher intensity than gray matter (equal to the intensity of the posterior limb of the internal capsule or optic tract); higher scores indicated more complete myelination. Using this scoring system, we evaluated the major white matter in the limbic system and related structures, including the alveus, the fimbria, the fornix (body of fornix), and the white matter of the parahippocampal gyrus on coronal MPR images; the alveus, fimbria, and white matter of

the parahippocampal gyrus were evaluated on sections that showed the hippocampal body. The anterior commissure was evaluated on a midsagittal MPR image. The mammillothalamic tract was not analyzed, since it could not be clearly delineated in some subjects.

Statistical Analysis

Pearson's correlation coefficient was used to evaluate the relationship between age and the relative percentages of the right and left hippocampal formations within the whole anterior temporal lobes. Wilcoxon's signed rank test was used to evaluate the right-left differences in volume of the hippocampal formations and anterior temporal lobes.

Results

Volumetric Measurements

MR images showed that the hippocampal formation was infolded deeper into the temporal lobe and that the hippocampal sulcus was nearly obliterated in all of the subjects. Thus, from early infancy, the basic morphology of the hippocampal formation is the same as that in the adult (22). However, the volumes of the hippocampal formations and temporal lobes increased sharply until the age of 2 years, continuing to increase slowly thereafter (Fig 3). The percentages of both the right and left hippocampal formations in each temporal lobe were inversely related to age; this relationship was statistically significant on the left ($r = -.308$; $P < .05$) but not on the right ($r = -.232$; $P = .13$) (Fig 4).

The hippocampal formations on the right side were larger than those on the left in 38 subjects (91%). In addition, the anterior temporal lobes on the right were larger than those on the left in 32 cases (76%). In all age groups, the mean volumes of the hippocampal formation and anterior temporal lobe on the right were larger than those on the left, and these differences were statistically significant ($P < .05$) in all age groups, except for the volumes of the anterior temporal lobes from 1 to 2 years of age (Table).

Myelination

The myelination of white matter progressed until the age of 2 years. The anterior commissure and fornix reached the maximum score (ie, 3) before 2 years of age, while the other three fasciculi reached the maximum score after 5 years of age (Fig 5). We also observed the myelinated longitudinal fasciculus in the parahippocampal gyrus, which runs just beneath the subiculum, by about 3 months of age (Fig 6).

Discussion

Development

The hippocampal formation refers to the functional unit consisting of the hippocampus (cornu ammonis), dentate gyrus, associated white matter

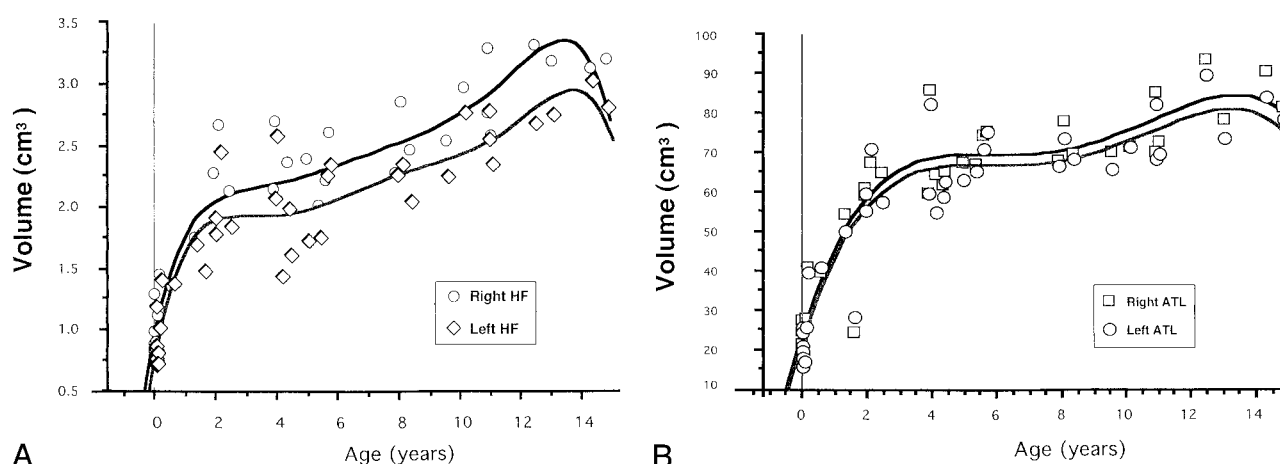

FIG 3. A and B, Plots of volumes of hippocampal formations (A) and anterior temporal lobes (B) by age. The volumes increased sharply until the age of 2 years, and continued to increase slowly thereafter. HF indicates hippocampal formation; ATL signifies anterior temporal lobe.

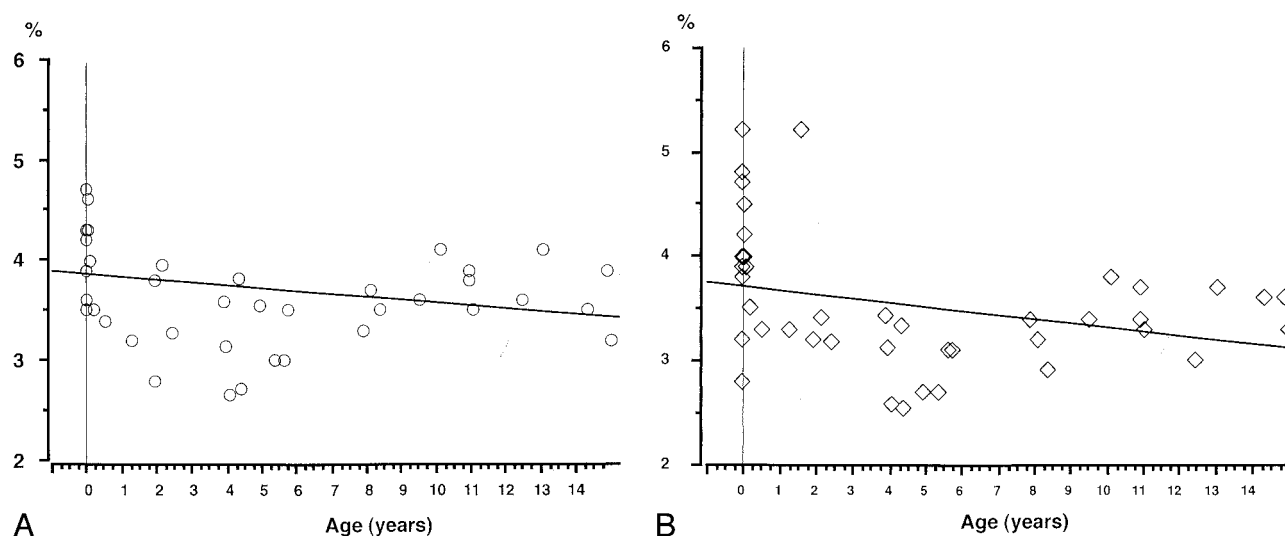

FIG 4. A and B, Correlation between the percentage of hippocampal formation in the temporal lobe and age. The percentage of both the right (A) and left (B) hippocampal formations in each temporal lobe showed a negative correlation with age.

Volumetric measurements of the hippocampal formations and anterior temporal lobes in all age groups

Age (y)	Mean Volume (SE) of HF and Asymmetry			Mean Volume (SE) of ATL and Asymmetry		
	Right HF	Left HF	P value	Right ATL	Left ATL	P value
<1	1.0 cm ³ (0.06)	0.9 cm ³ (0.65)	<i>P</i> < .01	24.9 cm ³ (1.99)	23.3 cm ³ (2.15)	<i>P</i> < .02
1-2	2.0 cm ³ (0.17)	1.9 cm ³ (0.13)	<i>P</i> < .05	55.6 cm ³ (6.41)	54.0 cm ³ (5.83)	NS
3-4	2.2 cm ³ (0.15)	1.9 cm ³ (0.17)	<i>P</i> < .05	67.8 cm ³ (3.90)	64.0 cm ³ (3.94)	<i>P</i> < .05
5-9	2.4 cm ³ (0.11)	2.2 cm ³ (0.08)	<i>P</i> < .05	72.2 cm ³ (1.54)	69.8 cm ³ (1.51)	<i>P</i> < .05
10-14	3.0 cm ³ (0.12)	2.7 cm ³ (0.08)	<i>P</i> < .01	79.7 cm ³ (2.94)	76.4 cm ³ (2.64)	<i>P</i> < .02

Note.—HF indicates hippocampal formation; ATL, anterior temporal lobe; SE, standard error.

(including the alveus, fimbria, and fornix), and subiculum (which comprises the medial and superior margins of the parahippocampal gyrus to the level of the hippocampus) (26, 27). Embryologically, the hippocampus belongs to the archicortex, which is part of the phylogenetically primitive cerebral allocortex and undergoes organization and maturation slower than the cerebral neocortex (21, 28-31).

This differential growth of the neocortex relative to the allocortex results in rotation of the telencephalic cavity, and most of the hippocampus is carried ventrally to lie in the inferomedial aspect of the temporal lobe (21).

Kretschmann et al (32) reported that the volume of the human hippocampal formation increases dramatically in the second half of pregnancy, while a

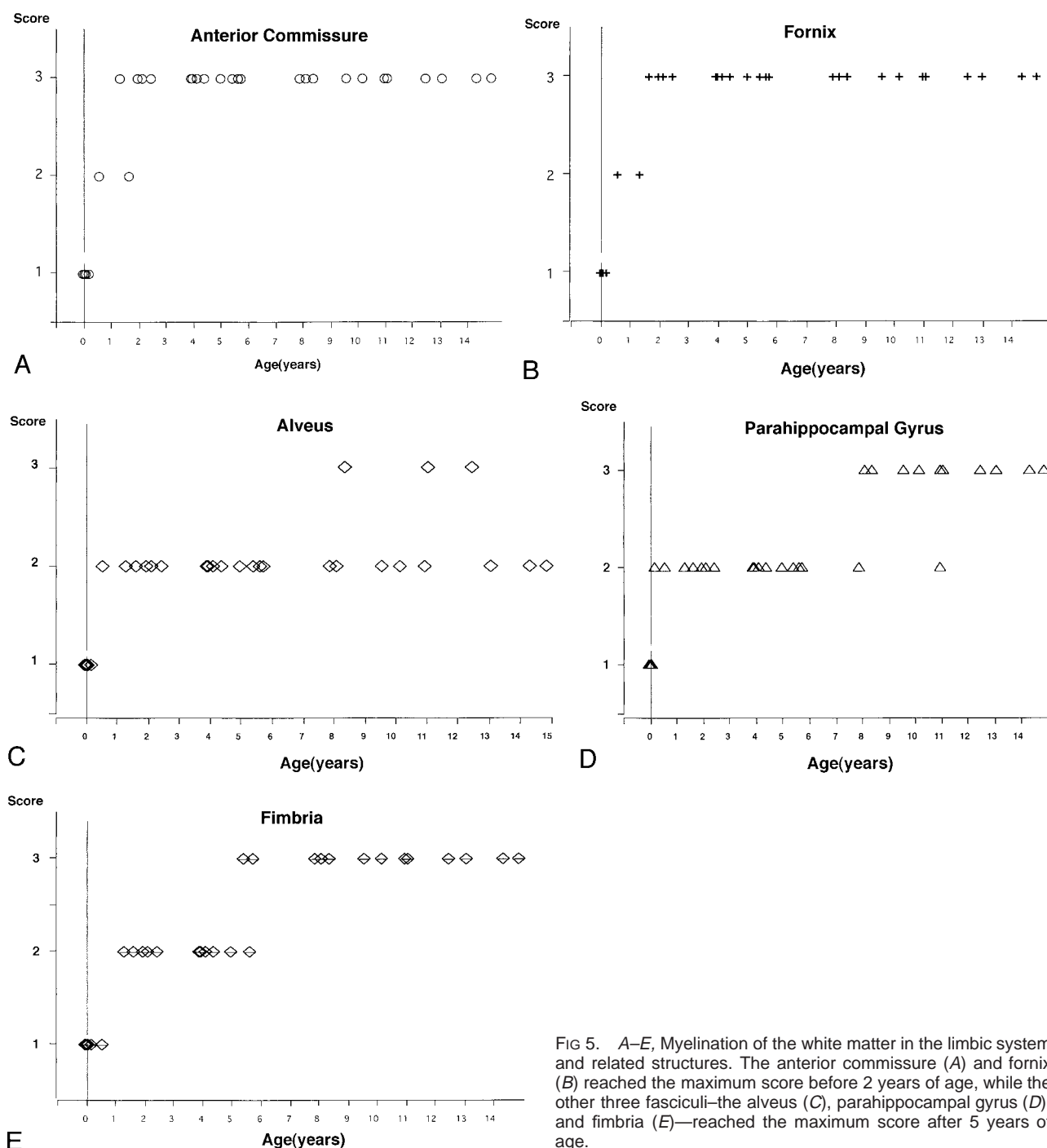

FIG 5. A–E, Myelination of the white matter in the limbic system and related structures. The anterior commissure (A) and fornix (B) reached the maximum score before 2 years of age, while the other three fasciculi—the alveus (C), parahippocampal gyrus (D), and fimbria (E)—reached the maximum score after 5 years of age.

still larger increase occurs in the first to second postnatal year; the largest increase in the hippocampal volume occurs in the postnatal period. They also emphasized that this growth spurt reaches its maximum in the second postnatal month of normal development. Our results showed that the volume of the hippocampal formations increased sharply until the age of 2 years and continued to increase slowly thereafter (Fig 3). Therefore, the hippocampal formations undergo a growth spurt in early infancy. The volumetric development of the anterior temporal lobes was similar to that of the hippocam-

pal formations. However, the percentages of the hippocampal formations in the temporal lobes showed a negative correlation with age; a significant correlation was seen in the left temporal lobe but not in the right (Fig 4). This finding also indicates that differential growth with developmental gradients between the archicortex of the hippocampus and temporal neocortex continues after the postnatal period, especially in the left temporal lobe.

Dobbing and Sands (33–35) identified a specific phase of rapid brain growth that coincides with vul-

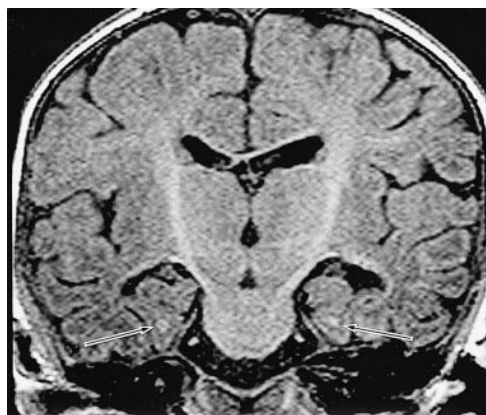

FIG 6. Longitudinal fasciculus in the parahippocampal gyrus in a 3-month-old boy. Coronal image shows the myelinated fasciculus beneath the subiculum (arrows).

nerability to nutritional and other growth restrictions. They also suggested that a normal brain growth spurt under good conditions may be a prerequisite for subsequent satisfactory bodily growth. Regarding their hypothesis, our finding that hippocampal and temporal growth spurts occur in early infancy may indicate that this period is not only important for neurological development related to functions of the limbic system but is also vulnerable to damage that may cause temporal lobe seizures.

Asymmetry

Recently, Jack et al (9) evaluated the right-left asymmetry of the temporal lobes in an adult population by MR volumetry and reported that the right anterior temporal lobe and hippocampal formation were significantly larger than those on the left in right- but not left-handed subjects. In the past, gross anatomic asymmetry has been reported in the temporal lobe. Since Geschwind and Levitsky (36) confirmed the presence of a larger left temporal planum, which is the area in the supratemporal plane behind Heschl's gyrus, in an autopsy study of 100 adult brains, such asymmetry has been associated with the presence of speech function lateralized to the left hemisphere. In 1975, Wada et al (37) found that the left temporal planum was larger than that on the right in most infants as well as adults. Although the relationship between the temporal planum and temporal lobe volume is unclear, we also found that the volumes of the hippocampal formations and anterior temporal lobes are asymmetric even in neonates and infants (pre-language population) (see Table). This finding may support the notion that the presence of temporal lobe asymmetry exists before the development of speech and language function.

Since information about handedness was not established in this study, we did not address the relationship between asymmetry of the temporal lobe and lateralization of the speech function. However,

MR-based volumetry in the immature temporal lobe should allow a more advanced investigation of the anatomic and functional relationships in the temporal lobe.

Myelination

Myelination is a continuously changing and accessible marker of maturation in the developing infant brain. Several authors (38–42) have documented the changes in MR corresponding to myelination of the white matter in the neonate and infant; a relatively normal adult appearance can be seen at age 2 years, and all major fiber tracts can be identified by age 3 years. Although our evaluation was limited to T1-weighted images, our MR findings were consistent with previous investigations. Myelination of the fornix and anterior commissure developed rapidly compared with other fasciculi, such as the alveus, fimbria, and white matter in the parahippocampal gyrus (Fig 5). This finding may reflect the fact that the fibers in the fornix and anterior commissure are more compact than those in other white matter tracts (43, 44). Meanwhile, the longitudinal fasciculus in the parahippocampal gyrus was clearly myelinated by about 3 months of age (Fig 6). This fasciculus runs just beneath the subiculum and seems to reach the entorhinal area of the temporal lobe; it therefore may be related to the circuit of Papez, in which fibers that extend from the anterior thalamic nucleus in turn project to the cingulum to reach the temporal lobe entorhinal area (45, 46). In the parahippocampal gyrus, there are many limbic fiber tracts other than the circuit of Papez, such as the polysynaptic intrahippocampal pathway, which involves the perforant path and Schaffer collaterals, the direct intrahippocampal pathway, and efferent fibers from the hippocampus, which can reach many cortical areas via the entorhinal and perirhinal cortices. In addition, the hippocampus receives afferent fibers from many areas that it projects to; one of these fibers is part of the circuit of Papez. Thus, it may be important to assess the myelination of the hippocampal formation and parahippocampal gyrus, since these limbic connections are believed to participate in the regulation of emotional behavior and to be integral to learning and memory processes (26, 46).

Conclusion

Using MR-based volumetry, we established developmental characteristics of the temporal lobe, such as a hippocampal growth spurt during early infancy, a growth difference between the hippocampal formation and the rest of the temporal lobe, and right-left asymmetry of the hippocampal formations and temporal lobes. We also found a fasciculus in the parahippocampal gyrus that myelinated early, which may be part of the circuit of Papez. Awareness of these normal developmental

events in the temporal lobe is important for understanding neurologic development related to the limbic system and its impairment.

References

- Naidich TP, Daniels DL, Haughton VM, et al. **Hippocampal formation and related structures of the limbic lobe: anatomic-MR correlation, I: surface features and coronal sections.** *Radiology* 1987;162:747-754
- Naidich TP, Daniels DL, Haughton VM, et al. **Hippocampal formation and related structures of the limbic lobe: anatomic-MR correlation, II: sagittal sections.** *Radiology* 1987;162:755-761
- Jack CR Jr, Sharbrough FW, Marsh WR. **Use of MR imaging for quantitative evaluation of resection for temporal lobe epilepsy.** *Radiology* 1988;169:463-468
- Petersen RC, Lack CR Jr, Smith G. **MRI temporal lobe volume measurements and memory function in normal aging.** *Neurology* 1991;41:341
- Achten E, Boon P, Poorter JD, et al. **An MR protocol for presurgical evaluation of patients with complex partial seizures of temporal lobe origin.** *AJNR Am J Neuroradiol* 1995;16:1201-1213
- Bronen RA, Fulbright RK, Kim JH, Spencer SS, Spencer DD, Al-Rodhan NRF. **Regional distribution of MR findings in hippocampal sclerosis.** *AJNR Am J Neuroradiol* 1995;16:1193-1200
- Baulac M, Saint-Hilaire JM, Adams C, Martinez M, Fontine S, Laplane D. **Correlations between magnetic resonance imaging-based hippocampal sclerosis and depth electrode investigation in epilepsy of the mesiotemporal lobe.** *Epilepsia* 1994;35:1045-1053
- Press GA, Amaral DG, Squire LR. **Hippocampal abnormalities in amnesic patients revealed by high-resolution magnetic resonance imaging.** *Nature* 1989;341:54-57
- Jack CR Jr, Twomey CK, Zinsmeister AR, Sharbrough FW, Petersen RC, Cascino GD. **Anterior temporal lobes and hippocampal formations: normative volumetric measurements from MR imaging in young adults.** *Radiology* 1989;172:549-554
- Bhatia S, Bookheimer SY, Gaillard WD, Theodore WH. **Measurement of whole temporal lobe and hippocampus for MR volumetry: normative data.** *Neurology* 1993;43:2006-2010
- Kaye JA, Swihart T, Howieson D, et al. **Volume loss of the hippocampus and temporal lobe in healthy elderly persons destined to develop dementia.** *Neurology* 1997;48:1297-1304
- Jack CR Jr, Sharbrough FW, Twomey CK, et al. **Temporal lobe seizure: lateralization with MR volume measurements of the hippocampal formation.** *Radiology* 1990;175:423-429
- Jack CR Jr, Petersen RC, O'Brien PC, Tangalos EG. **MR-based hippocampal volumetry in the diagnosis of Alzheimer's disease.** *Neurology* 1992;42:183-188
- Watson C, Andermann F, Gloor P, et al. **Anatomic basis of amygdaloid and hippocampal volume measurement by magnetic resonance imaging.** *Neurology* 1992;42:1743-1750
- Jack CR Jr, Sharbrough FW, Cascino GD, Hirschorn KA, O'Brien PC, Marsh WR. **Magnetic resonance image-based hippocampal volumetry: correlation with outcome after temporal lobectomy.** *Ann Neurol* 1992;31:138-146
- Cendes F, Andermann F, Dubeau F, et al. **Early childhood prolonged febrile convulsions, atrophy and sclerosis of mesial structures, and temporal lobe epilepsy: an MRI volumetric study.** *Neurology* 1993;43:1083-1087
- Trenerry MR, Jack CR, Sharbrough FW, et al. **Quantitative MRI hippocampal volumes: association with onset and duration of epilepsy, and febrile convulsions in temporal lobectomy patients.** *Epilepsy Res* 1993;15:247-252
- Lehericy S, Baulac M, Chiras J, et al. **Amygdalohippocampal MR volume measurements in the early stages of Alzheimer disease.** *AJNR Am J Neuroradiol* 1994;15:927-937
- Hasboun D, Chantome M, Zouaoui A, et al. **MR determination of hippocampal volume: comparison of three methods.** *AJNR Am J Neuroradiol* 1996;17:1091-1098
- Atlas SW, Zimmerman RA, Bilaniuk LT, et al. **Corpus callosum and limbic system: neuroanatomic MR evaluation of developmental anomalies.** *Radiology* 1987;162:755-761
- Baker LL, Barkovich AJ. **The large temporal horn: MR analysis in developmental brain anomalies versus hydrocephalus.** *AJNR Am J Neuroradiol* 1992;13:115-122
- Kier EL, Kim JH, Fulbright RK, et al. **Embryology of the human fetal hippocampus: MR imaging, anatomy, and histology.** *AJNR Am J Neuroradiol* 1997;18:525-532
- Talairach J, Tournoux P. *Co-planar Stereotaxic Atlas of the Human Brain.* New York: Thieme; 1988
- Luft AR, Skalej M, Welte D, et al. **Reliability and exactness of MRI-based volumetry: a phantom study.** *J Magn Reson Imaging* 1996;6:700-704
- Choi SM, Lee JE, Kim J, et al. **Volumetric object reconstruction using the 3D-MRF model-based segmentation.** *IEEE Trans Med Imaging* 1997;16:887-892
- Duvernoy HM. *The Human Hippocampus: Functional Anatomy, Vascularization and Serial Sections with MRI.* New York: Springer; 1998
- Bronen RA. **Hippocampal and limbic terminology.** *AJNR Am J Neuroradiol* 1992;13:943-945
- Stanfield BB, Cowan WM. **The development of the hippocampal region.** In: Peters A, Jones EG, eds. *Cerebral Cortex: Development and Maturation of the Cerebral Cortex.* New York: Plenum; 1988;7:91-131
- Barr ML. *The Human Nervous System.* Hagerstown, MD: Harper & Row; 1979:216-221
- Green JD. **The hippocampus.** *Physiol Rev* 1964;44:561-608
- Hines M. **Studies in the growth and differentiation of the telencephalon in man: the fissura hippocampi.** *J Comp Neurol* 1922;34:73-171
- Kretschmann HJ, Kammradt G, Krauthausen I, Sauer B, Wingert F. **Growth of the hippocampal formation in man.** *Bibl Anat* 1986;28:27-52
- Dobbing J, Sands J. **Vulnerability of developing brain, IX: the effect of nutritional growth retardation on the timing of the brain growth spurt.** *Biol Neonate* 1971;19:363-378
- Dobbing J, Sands J. **Quantitative growth and development of human brain.** *Arch Dis Child* 1973;48:757-767
- Dobbing J, Sands J. **Comparative aspects of the brain growth spurt.** *Early Hum Dev* 1979;3:79-83
- Geschwind N, Levitsky W. **Left/right asymmetries in temporal speech region.** *Science* 1968;161:186-187
- Wada JA, Cleak R, Hama A. **Cerebral hemispheric asymmetry in humans: cortical speech zone in 100 adult and 100 infant brains.** *Arch Neurol* 1975;32:239-246
- Holland BA, Haas DK, Norman D, et al. **MRI of normal brain maturation.** *AJNR Am J Neuroradiol* 1986;7:201-208
- Lee BCP, Lipper E, Nass R, et al. **MRI of the central nervous system in neonates and young children.** *AJNR Am J Neuroradiol* 1986;7:605-616
- McArdle CB, Richardson CJ, Nicholas DA, et al. **Developmental features of the neonatal brain: MR imaging, I: gray-white matter differentiation and myelination.** *Radiology* 1987;162:223-229
- Barkovich AJ, Kjos BO, Jackson DE Jr, et al. **Normal maturation of the neonatal and infant brain: MR imaging at 1.5 T.** *Radiology* 1988;166:173-180
- Curnes JT, Burger PC, Djang WT, Boyko OB. **MR imaging of compact white matter pathway.** *AJNR Am J Neuroradiol* 1988;9:1061-1068
- Binkov SM, Glezer II. *The Human Brain in Figures and Tables: A Quantitative Handbook.* New York: Plenum; 1968
- Tomasch J. **A quantitative analysis of the human anterior commissure.** *Acta Anat (Basel)* 1957;30:902-906
- Papez J. **A proposed mechanism of emotion.** *Arch Neurol Psychiatry* 1937;38:725-743
- Mark LP, Daniels DL, Naidich TP, Hendrix LE. **Limbic connections.** *AJNR Am J Neuroradiol* 1995;16:1303-1306