



Discover Generics

Cost-Effective CT & MRI Contrast Agents



FRESENIUS
KABI

WATCH VIDEO

AJNR

MR Imaging in Pseudoxanthoma Elasticum

Massoud Hemmati, Jeffrey Rosengarten and Daniel B. Hier

AJNR Am J Neuroradiol 1989, 10 (5 suppl) S60

http://www.ajnr.org/content/10/5_suppl/S60.citation

This information is current as
of June 18, 2025.

MR Imaging in Pseudoxanthoma Elasticum

Grönblad-Strandberg syndrome known as pseudoxanthoma elasticum (PXE) is a rare connective tissue disorder, the inheritance of which shows both autosomal and recessive characteristics [1]. The disease most commonly involves the skin, eyes, cardiovascular system, and gastrointestinal tract [2]. The vascular connective tissue supporting the retina, known as the Bruch membrane, tends to calcify [3]. Arterial calcifications may result in a variety of clinical manifestations including hypertension; angina; and neurologic deficits caused by ischemia, infarction, or hemorrhage [4, 5].

Case Report

A 43-year-old man was referred to us in September 1987 for consultation and evaluation of a variety of neurologic disturbances. He had a 3-year history of progressive visual loss, right-sided pulsatile tinnitus, and paroxysmal dizzy spells on rapid head movements. He had experienced a right retinal hemorrhage in 1984 and a left retinal hemorrhage in 1985. The presence of cutaneous papular lesions had led eventually to histopathologic confirmation of PXE by axillary biopsy. Our initial neurologic evaluation was unremarkable with the exception of poor visual acuity. Otologic examination revealed spontaneous and posturally induced nystagmus and right-sided recruitment on caloric testing, consistent with a CNS lesion. MR imaging (1.5-T) of the head was performed (Fig. 1).

Discussion

CT findings in PXE have been described as ischemic infarctions, generalized atrophy, and subarachnoid hemorrhage [3–6]. The English-language MR literature contains no reports of characteristic features describing brain lesions of PXE. The only report of such a case is in the Japanese literature: Maeda et al. [5] described MR of the brain revealing high-intensity lesions in a patient with PXE. The lesions corresponded to low-attenuation areas on the patient's brain CT, and angiography proved that the lesions were caused by infarctions.

The long list of differential diagnosis of increased signal on T2-weighted images include ischemia, infarction, infection, primary demyelinating disease, dementia, neoplasm, connective tissue disease, radiation injury, gliosis, and normal aging [7–9]. In our case, MR shows multiple small areas of increased signal intensity on T2-weighted images in the basal ganglia and deep white matter. In light

of our patient's age and clinical history, these findings probably are not caused by either the aging process or other etiologies such as infection, demyelinating disease, neoplasm, or exposure to radiation. We suggest that these findings are consistent with lacunar infarctions. The ischemic infarctions are probably due to occlusion of small penetrating arteries injured by connective tissue changes caused by PXE. Correlation with histopathology and future MR studies of other PXE patients are required to confirm this hypothesis.

Massoud Hemmati

Jeffrey Rosengarten

Daniel B. Hier

Michael Reese Hospital and Medical Center

Chicago, IL 60616

REFERENCES

- McKusick V. *Mendelian inheritance in man: catalogs of autosomal dominant, autosomal recessive and X-linked phenotypes*, 6th ed. Baltimore: Johns Hopkins University Press, 1983
- Schaber DC, Wingfield CD, Maxfield DL. Grönblad-Strandberg syndrome: report of a case and review of the literature. *J Am Osteopath Assoc* 1980;79:326–331
- Fasshauer K, Reimers CD, Gnau HJ, Stempel I, Rossberg C. Neurological complications of Grönblad-Strandberg syndrome. *J Neurol* 1984;231:250–252
- Iqbal A, Alter M, Lee SH. Pseudoxanthoma elasticum: a review of neurological complications. *Ann Neurol* 1978;4:18–20
- Maeda Y, Uchiyama S, Soma Y, Aikawa T, Kobayashi I, Maruyama S. A case of pseudoxanthoma elasticum showing various heteroptics due to infarction of right parieto-occipital lobe. *No To Shinkei (Brain and Nerve)* 1987;39:251–256
- Araki Y, Imai S, Saitoh A, Ito T, Shimizu K, Yamada H. A case of carotid rete mirabile associated with pseudoxanthoma elasticum: a case report. *No To Shinkei (Brain and Nerve)* 1986;38:495–500
- Sheldon JJ, Siddharthan R, Tobias J, Sheremata WA, Solia K, Viamonte M Jr. MR imaging of multiple sclerosis: comparison with clinical and CT examinations in 74 patients. *AJNR* 1985;6:683–690
- Fazekas F, Chawlik JB, Alavi A, Hurtig HI, Zimmerman RA. MR signal abnormalities at 1.5 T in Alzheimer's dementia and normal aging. *AJNR* 1987;8:421–426
- Young IR, Randell CP, Kaplan PW, James A, Bydder GM, Steiner RE. Nuclear magnetic resonance (NMR) imaging in white matter disease of the brain using spin-echo sequences. *J Comput Assisted Tomogr* 1983;7:290–294

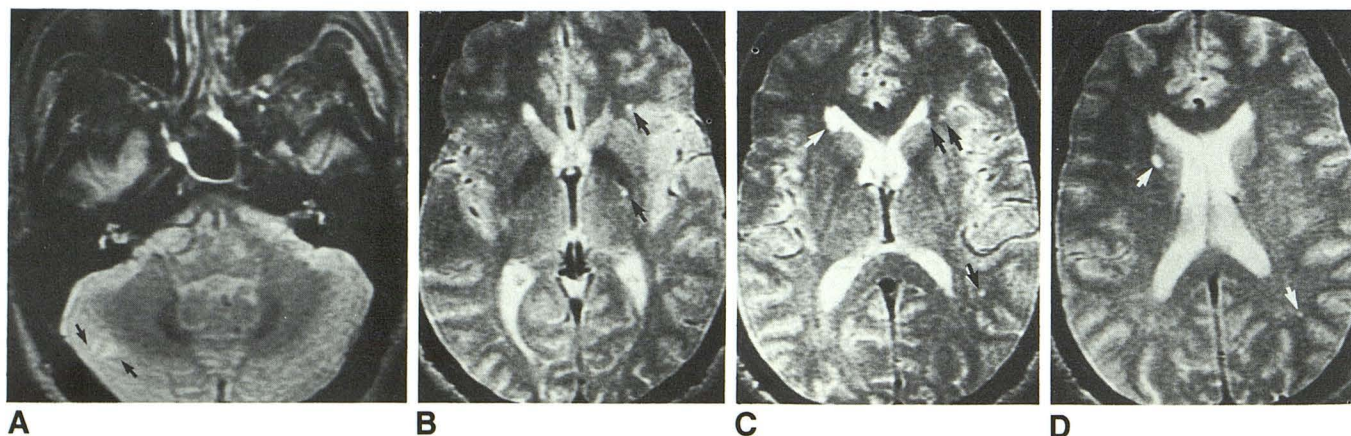

Fig. 1.—Abnormal high-intensity lesions in pseudoxanthoma elasticum.

A–D, Spin-echo axial MR images (2000/70) show multiple high intensities (arrows) in both basal ganglia, deep white matter, and right cerebellum.