



Discover Generics

Cost-Effective CT & MRI Contrast Agents



FRESENIUS
KABI

WATCH VIDEO

AJNR

Celebrating 35 Years of the AJNR: September 1980 edition

AJNR Am J Neuroradiol 2015, 36 (9) 1791

doi: <https://doi.org/10.3174/ajnr.P0002>

<http://www.ajnr.org/content/36/9/1791.citation>

This information is current as
of June 22, 2025.

Celebrating 35 Years of the AJNR

September 1980 edition

403

Diastematomyelia in Children: Metrizamide and CT Metrizamide Myelography

Giuseppe Scotti¹
Mark A. Musgrave
Derek C. Harwood-Nash
Charles R. Fitz
Sylvester H. Chuang

Diastematomyelia is an uncommon dysraphic lesion of the spine which has been diagnosed more frequently since the advent of newer diagnostic methods. A series of 21 cases was examined using metrizamide myelography and computed tomographic metrizamide myelography (CTMM) over a 3-year period. These examinations, in addition to plain radiographs of the spine, have demonstrated certain features of diastematomyelia hitherto unreported. A bony or cartilaginous spur was an uncommon finding, occurring in only six cases. Also, the split spinal cord was found within an unsplit dural sac in 15 cases. Coexistent tethering of the spinal cord, even in the absence of a spur, was present in 16 of the 21 cases. CTMM proved superior to metrizamide myelography in demonstrating the spinal cord anomalies; plain films and CT are complementary in showing the bony anomalies. The radiographic investigative protocol of diastematomyelia includes plain anteroposterior and lateral spine films, metrizamide myelography, and CTMM. Conventional tomography and plain CT are unnecessary; improved density resolution and availability of computed radiographic anteroposterior and lateral scout views will further reduce the need for plain films and intrathecal injection of contrast medium.

Computed tomography (CT), metrizamide myelography (MM), and computed tomographic metrizamide myelography (CTMM) have, in recent years, added a new dimension to the diagnosis of dysraphic lesions of the spine [1-3]. An uncommon condition in this group of anomalies is diastematomyelia, which is anatomically characterized by a longitudinal splitting of the spinal cord at one or more vertebral levels, usually in the lower thoracic and upper lumbar area, sometimes associated with a bony, cartilaginous, or fibrous spur lying within the spinal canal and protruding through the dural sac into the spinal cord. This is distinct from diplomyelia which is a true duplication of the spinal cord with two discrete dural sacs and two pairs of anterior and posterior nerve roots, and which is very rarely diagnosed during life.

Known to be associated with the following extensive spina bifida, fusion of vertebral bodies, and increased proliferation in part or in whole on controversial and several theories of embryogenesis [4-6]. These anomalies of the neural tube from the 6th week of gestation, leading to (1) the neural tube [4, 5] and (2) a tail intestinal fistula [6]. According to the latter theory, congenital hemivertebra, butterfly vertebra, neural cysts, and intraspinal bony



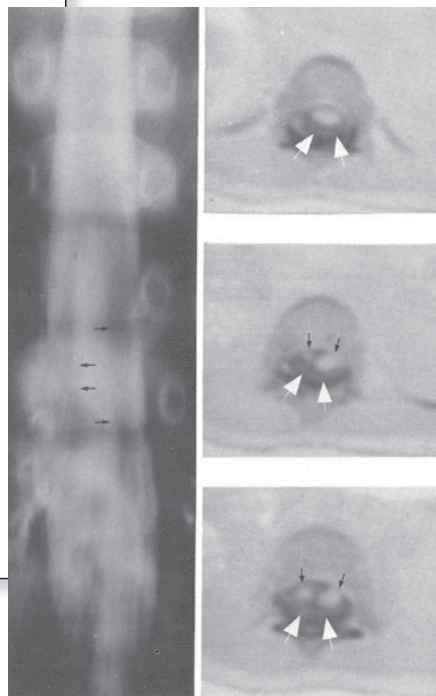

Intravenous Angiography Using Digital Video Subtraction: Intravenous Cervicocerebrovascular Angiography

379

Peter C. Christenson¹
Theron W. Oviatt
H. Donald Fisher III
Merryl M. Frost
Sol Nudelman
Hans Roehrig

The clinical application of intravenous angiography to study the cervicocerebrovascular system using the digital video subtraction system described in a companion article is reported. About 0.75 ml/kg of a standard 76% iodine contrast solution is injected into an antecubital vein using a power injector. Then 15-20 exposures of the head and neck region at a 1/sec rate are made on the image intensifier. The images are recorded by a high performance video system and the output signal is digitized for subsequent computer manipulation. The subtraction images of these vessels produced by the computer show the vessels clearly, even though they contain very low concentrations of contrast media. Standard exposure factors of 75-80 kVp, 9-10 msec at 800-1,000 mA are used. Clinically pertinent features of the data alteration and flow through the system and the step-by-step computer procedures used to achieve and analyze the various forms of subtracted images are described.

Five experimental and clinical cases demonstrate applications of cervicocerebrovascular disease: (1) evaluating the effects of an atherosclerotic; (2) providing a screening angiographic tomatic bruits and/or positive noninvasive studies; (3) significant generalized vascular disease either preclude contraindications to transarterial catheterization; (4) evaluate patients in whom standard angiography has higher risk; asymptomatic patients who are medically at higher risk lesions. Numerous examples of the various types of image: (1) linear subtraction; (2) logarithmic subtraction; (3) alt enhancement (map slope); (4) the usefulness of a series (5) the importance of multiple projections with this technique.

Intravenous angiography has added to the armamentarium for evaluation of atherosclerotic disease [1-3]. A satisfactory intravenous angiographic technique, in visualizing and screening the entire cervicocerebrovascular system, although selective transarterial angiography. Although selective transarterial angiography to play a major role in the detailed radiographic diagnosis of intracranial lesions, it is not appropriately used in vessels. Because it has a small, but essentially in skilled hands, it is a test with inappropriately high risk in asymptomatic patients. This morbidity increases significantly. Intravenous angiography provides an alternative method in patients in whom either a screening examination is contraindicated or unachievable.

With the system described in our companion article, clinically diagnostic images of the cervical arteries are obtained. We can use these images to make a decision on operative versus nonoperative care in about 80% of our angiograms, questionably positive findings were angiography.



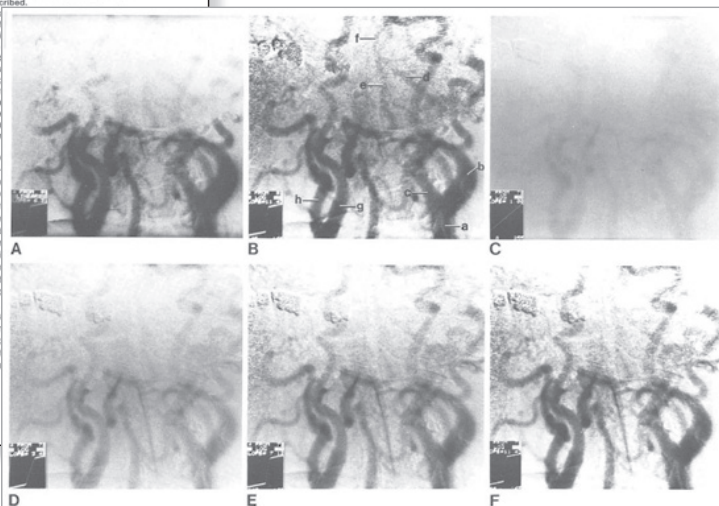

Received April 17, 1980; accepted May 13, 1980.

Presented in part at the annual meeting of the American Society of Neuroradiology, Toronto, Canada, May 1979.

This work was supported by National Heart, Lung, and Blood Institute grant R01-HL-27031.

¹ All authors: Department of Radiology, University of Arizona, Tucson, AZ 85724. Address reprint requests to P. C. Christenson.

This article appears in September/October 1980 AJNR and December 1980 AJR.

AJNR 1:379-386, September/October 1980
0195-9581/80/0104-0379\$02.00
© American Roentgen Ray Society